REVIEW ARTICLE





Peri-operative management of percutaneous fetoscopic spina-bifida repair: a descriptive review of five cases from the United Kingdom, with focus on anaesthetic implications

C.D. Goonasekera,^a V.A. Skelton,^a B. Zebian,^b K. Nicolaides,^c D. Araujo Lapa,^d M. Santorum-Perez,^e C. Bleil,^b A. Hickey,^f R. Bhat, ^f B.E. Oliva Gatto^g

^aDepartment of Anaesthesia. King's College Hospital. London. UK

^bDepartment of Neurosurgery, King's College Hospital, London, UK

^cFetal Medicine Research Institute, King's College Hospital, London, UK

^dDepartment of Obstetrics and Fetal Medicine, Hospital Israelita Albert Einstein, Sao Paulo, Brazil

^eDepartment of Obstetrics and Fetal Medicine, Fetal Medicine Research Institute, King's College Hospital, London, UK

^fDepartment of Neonatology, King's College Hospital, London, UK

^gDepartment of Anaesthesia, Hospital Israelita Albert Einstein, Sao Paulo, Brazil

ABSTRACT

We present a case-based review of the first five percutaneous fetoscopic in-utero spina bifida repair procedures undertaken in the UK. Our focus is on implications of anaesthesia and analgesia for the mother and fetus, provision of uterine relaxation and fetal immobilisation while providing conditions conducive to surgical access. Minimising risks for fetal acidosis, placental and fetal hypoperfusion, maternal and fetal sepsis and maternal fluid overload were the foremost priorities. We discuss optimisation strategies undertaken to ensure fetal and maternal well-being under anaesthesia, shortcomings in the current approach, and possible directions for improvement.

© 2020 Elsevier Ltd. All rights reserved.

Keywords: Percutaneous fetoscopic spina-bifida repair; Transplacental anaesthesia; Fetal monitoring; Depth of anaesthesia; Uterine tocolysis

Introduction

Spina bifida results from abnormal development and incomplete closure of the neural tube and affects 33-48 per 100 000 live births globally.¹ Current practice is surgical repair within 1-2 days of birth. Recently, several animal and human reports have suggested that prenatal repair could offer better postnatal neurological function.^{2,3} In 2011, the Management of Myelomeningocele Study (MOMS) compared open (hysterotomy) prenatal repair with the standard postnatal technique. They found reduced rates of neurosurgical intervention for hydrocephalus in a significant proportion of those treated prenatally and an improved composite score for mental development and motor function at 30 months.^{4,5} However, it was associated

Accepted April 2020

with increased rates of preterm birth (13% before 30 weeks' gestation) and uterine dehiscence.

In the quest to reduce maternal and fetal complications, fetoscopic approaches have been adopted by many centres around the world with promising results.^{6–8} There is no published guidance on optimal modes of anaesthesia. We report our first experiences of percutaneous fetoscopic spina bifida repair, including optimisation strategies undertaken to ensure fetal and maternal well-being under anaesthesia, shortcomings of the current approach and directions for improvement in the future.

Case series

Eligibility

The MOMS trial criteria were used to determine eligibility for antenatal repair. All cases had fetal spina bifida recognised on antenatal ultrasound and confirmed by magnetic resonance imaging (MRI) early in the second

Correspondence to: C. Goonasekera, Department of Anaesthetics, King's College Hospital, Denmark Hill, London SE5 9RS, UK. E-mail address: chula.goonasekera@nhs.net

trimester. None of the fetuses had any other congenital abnormalities. The parents were counselled on the options available for repair and, following a multidisciplinary discussion, the percutaneous fetoscopic approach was offered. The parents gave consent and surgery was scheduled for the late second trimester.

Operative course

Extensive pre-operative planning was undertaken with advice from international experts. All team members participated in a simulation on the day of surgery.

Before surgery, the women were fasted, provided with standard antacid premedication and anti-thromboembolic stockings, and given rectal (PR) indomethacin pre-operatively. Following 100 mg 12 h preoxygenation, a rapid sequence induction was carried out with intravenous (IV) fentanyl 3 µg/kg, propofol 1.5 mg/kg and rocuronium 0.8 mg/kg. This generally achieved a bispectral index (BIS) of 25-30. Following intubation, positive-pressure ventilation was established with hyperventilation during intra-uterine carbon dioxide (CO_2) insufflation to maintain end-tidal CO_2 (ETCO₂) below 3.5 kPa. Antibiotic prophylaxis was administered at induction (cefuroxime 1.5 g in case 1 and clindamycin 600 mg in cases 2-5), with three further doses postoperatively.

Anaesthesia was maintained with sevoflurane at a minimum alveolar concentration (MAC) of 0.4–1, intravenous propofol infusion 2–3 mg/kg/h and remifentanil infusion 10 μ g/kg/h adjusted to maintain cardiovascular stability. The depth of maternal anaesthesia was monitored using BIS and maintained at 40.⁹ An arterial line was inserted to assist regular sampling and cardiovascular monitoring.

A phenylephrine infusion was titrated to maintain a target mean maternal blood pressure (65–70 mmHg in cases 1 and 2 and 80 mmHg in cases 3–5) during the procedure. Atropine 600 μ g (cases 3–5) was given if the maternal heart rate fell below 60/min. A glyceryl trinitrate (GTN) infusion was available (50 mg/50 mL) to provide additional uterine relaxation. This was required in case 4 during which intermittent uterine contractions were observed following an intraperitoneal CO₂ leak during the procedure.

All women were placed in a semi-lithotomy/supine position, a urinary catheter inserted and PR indomethacin 100 mg given for uterine tocolysis. An 18-gauge needle was inserted into the uterus under ultrasound guidance and 500 mL of warm Ringer's lactate solution infused. Four percutaneous ports (in case 1) and three ports (in cases 2–5) were respectively inserted into the uterus under ultrasound guidance. Approximately 1 L of amniotic fluid was removed and humidified warm CO_2 insufflated. The uterine 'opening pressure' was measured and the maximum insufflation pressure set at 4 mmHg above it.¹⁰ In cases 2–5, pressure was main-

tained at 2–3 mmHg above the opening pressure. We observed momentary drops in blood pressure during the insertion of trocars. Uterine insufflation with CO_2 seemed most stimulating for the mother, with a rise in blood pressure and BIS that was mitigated by IV morphine. The spinal defect was dissected by the neurosurgeon and repaired with a bio-cellulose patch placed over the neural placode (exposed open spinal cord), covered by an additional layer of a skin substitute (Nevelia[®], Symatese, Montpelier, France) as needed (Fig. 1).

The uterine cavity was irrigated with warm (37 °C) Ringer's lactate solution, antibiotic instilled (cefuroxime 1.5 g in case 1, clindamycin 500 mg in cases 2-5) and the cavity re-filled with 1L Ringer's lactate solution or the drained amniotic fluid if not blood-stained.¹¹ Uterine tone was restored with termination of the GTN infusion and sevoflurane inhalation 5 min before removal of the trocars. Intravenous anaesthesia was maintained during uterine port-site haemostasis and closure of abdominal wounds. The duration of the procedure ranged from 4.0 to 5.5 h. Maternal temperature was monitored and maintained with a warm-air blanket. Women received IV paracetamol 1 g, IV metoclopramide 10 mg and PR indomethacin 100 mg. The maternal blood loss was approximately 150-200 mL and total fluids during the procedure limited to Hartmann's solution 1000-1500 mL. Following recovery from general anaesthesia, the mothers and fetuses were observed in the obstetric high dependency unit for 24-48 h. Adequate pain control was achieved with regular paracetamol and doses of oral morphine (0.15 mg/kg) except in case 2, for whom morphine patient controlled analgesia followed by epidural analgesia was required from days 2-4 because of intermittent shooting postoperative pain triggered by fetal movements impinging upon the uterine wounds. None of the women required a blood transfusion. There were no post-procedure placental abruptions or uterine dehiscences.

Fetal monitoring

Intra-operative fetal monitoring was obstetrician led. For case 1 this included pre- and postoperative ultrasound assessment of umbilical and middle cerebral artery blood flow and cardiotocogram (CTG), with visual monitoring of the umbilical cord pulsation intra-operatively. The uterine and middle cerebral artery blood flows were reported as normal before and after surgery. The beat-to-beat variation of the fetal heart on CTG was reduced postoperatively in case 1, although the baseline rate remained normal. Normal fetal movements were felt by the mother 48 h post-surgery.

In cases 2–5, additional intra-operative fetal monitoring was instituted every 15 min using a Doppler probe placed on the maternal flank under sterile conditions to gain umbilical artery signals from the umbilical cord, below the amniotic fluid level so as to avoid the CO_2

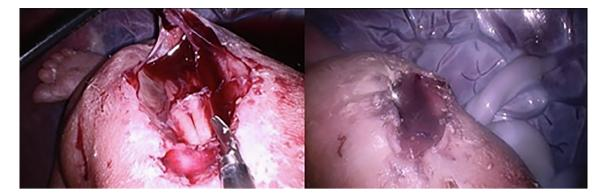

Fig. 1 Completed fetoscopic patch repair of the spina-bifida (case 1)

interface (Fig. 2). This fetal umbilical cord blood flow study was used to calculate the pulsatility index (PI), the systolic velocity-diastolic velocity/mean velocity, which is a measure of umbilical cord forward blood flow, and placental resistance.¹² The PI reduced with increasing gestation. A PI <1.0 was considered healthy and a rising value from baseline a cause for concern.

Fetal outcomes

A summary of fetal outcomes is shown in Table 1. Baby case 1 was born in a good condition, weighing 1.49 kg (<50th centile), but required intubation, surfactant and continuous positive-airway pressure for acute respiratory distress syndrome (ARDS) for 48 h. Haemoglobin concentration at birth was 101 g/L, platelet count 327×10^9 /L, total white cell count 58.3×10^9 /L, s. Na 134 mmol/L and s. K 5.0 mmol/L. The cranial ultrasound performed on day 1 showed subtle changes suspicious of periventricular leukomalacia and

ventriculomegaly (Fig. 3). On neurological examination, the baby displayed good power and movement in all limbs and normal anal tone, and the bladder scan was within the normal range. At 48 h, there was renal impairment with the s. creatinine rising to a maximum of 289 µmol/L. This was managed without dialysis. There was no positive culture but sepsis was considered likely and treated. At two weeks of age, the baby developed a pulmonary haemorrhage and required mechanical ventilation and a course of antibiotics again. Ventricular index and occipito-frontal head circumference (OFC) increased in size, this being resolved by regular tapping initially and a ventriculo-peritoneal shunt (VP). His course continued to be complicated by respiratory issues. The baby died from complications of severe aspiration pneumonia at three months of age.

Babies 2–5 were born in good condition and their spinal wounds healed well. All were at home at the time of this review. The haemoglobin at birth in case 2 was

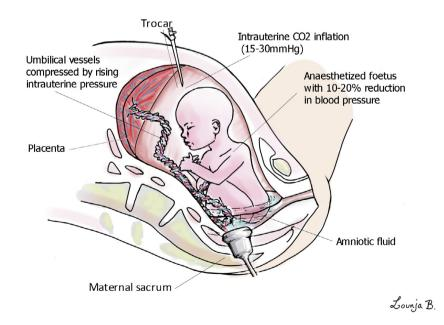

Fig. 2 An illustration outlining uterine CO₂ inflation during fetoscopy and umbilical cord blood flow monitoring

| Case number | Gestation at fetoscopic repair (weeks + days) | Onset of labour | Mode of delivery | Gestation at birth (weeks + days) Apgar scores at 1, 5 min | Infant age at this review (months, days) Current status |
|-------------|--|--------------------|---------------------|---|--|
| 1 | 27 + 6 | Spontaneous | Forceps | 30 + 3 8, 10 | VP-shunt Died at 3 months from complications of prematurity |
| 2 | 27 + 3 | Spontaneous | CS | 32 + 5 2 ,9 | 7 months, 4 days VP shunt Well |
| 3 | 29 + 3 | Spontaneous | SVD | 34 + 4 9, 10 | 3 months, 17 days Well |
| 4 | 28 + 0 | Spontaneous | CS | 32 + 4 8, 10 | 1 month, 14 days Well Talipes |
| 5 | 28 + 4 | Spontaneous | CS | 35+6 9, 10 | 1 month Well |

Table 1 Demographic outline of cases

CS: caesarean section; SVD: spontaneous onset vaginal delivery; VP: ventriculo-peritoneal.

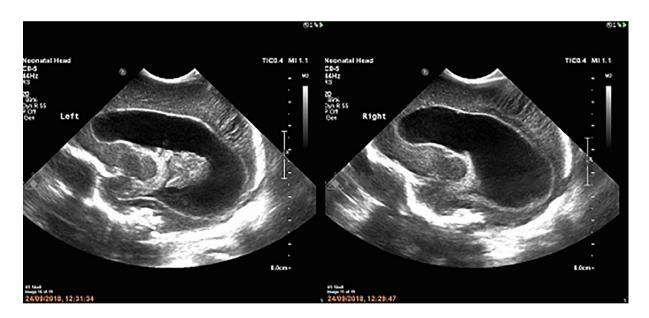

Fig. 3 Left and right neonatal cranial ultrasound images at birth (case 1)

152 g/L. All these babies are regularly monitored for hydrocephalus and two have required VP shunt insertion (Table 1).

Discussion

Experience in providing maternal and fetal anaesthesia has been gained from ex-utero intrapartum treatment (EXIT) procedures.¹³ The aims of feto-maternal anaesthesia include fetal immobility, uterine relaxation and tocolysis, reducing the risk of sepsis, and preventing placental-fetal hypoperfusion and fetal acidosis.

Choice of anaesthetic

Inhalational agents, propofol, fentanyl and remifentanil given to the mother will all cross the placenta to provide anaesthesia and analgesia to the fetus.¹³ If regional anaesthesia is used, separate provision of fetal anaesthesia and analgesia by direct fetal intramuscular injection is necessary. Drugs given to the fetus also have the potential to cross the placenta into the maternal circulation. Although the doses are significantly smaller, drug specific implications for the mother and fetal oxygenation have been reported.¹⁴ Maternal hypotension is more common during regional anaesthesia and injudi-

cious over-infusion of IV fluid risks fluid overload and pulmonary oedema.^{15–17} There is a further risk from absorption of amniotic and irrigating fluid through the myometrium and fluid retention due to tocolytic agents, especially beta-agonists, magnesium sulphate and atisoban, all of which contribute to maternal pulmonary oedema independent of anaesthetic technique. We opted for fluid-restrictive general anesthesia.^{18–22}

We used a rapid sequence induction with cricoid pressure and tracheal intubation to reduce the risk of aspiration of gastric contents. General anaesthesia with controlled ventilation allowed manipulation of maternal $_{\rm FT}$ CO₂ (and hence fetal arterial CO₂) in response to uterine insufflation. Animal studies suggest that fetal acidosis may predispose to preterm delivery.²³ A study evaluating the consequences of a pneumoperitoneum on mid-term sheep fetuses reported that CO₂ inflation to 15 mmHg for 90-120 min induced fetal respiratory acidosis and correction via maternal hyperventilation was late and incomplete.²⁴ Acidosis was not demonstrated in umbilical venous blood in three human fetuses submitted to partial amniotic CO₂ inflation and CO₂ humidification,²⁵ but as umbilical venous blood is already equilibrated with maternal blood it may not give a reliable assessment of fetal acidosis. Umbilical arterial blood sampling is not feasible during fetoscopy because the sample would be contaminated by the pressurised CO₂ environment and because of the risk of CO₂ embolus.²⁶

Multimodal balanced anaesthesia has been used in fetoscopic surgery to minimise the perceived risks of any one agent to the mother and fetus.^{17,27-30} Incomplete myelination and synaptic activation make the fetus more sensitive to volatile agents and analgesics.³¹ Animal studies suggest loss or death of brain cells and impaired neurocognitive function following anaesthetic exposure in neonates and late gestation fetuses.³² Human studies in this area are limited and currently inconclusive. In 2016, the US Food and Drug Administration issued a warning regarding potential impaired brain development in children following exposure to inhalational agents (isoflurane, sevoflurane, desflurane) and intravenous agents (propofol, midazolam) in the third trimester of pregnancy, especially in procedures lasting >3 h.³³ The consequences of anaesthetic exposure in the second trimester when fetal surgical procedures are performed is unclear, although there is evidence that brief exposure is not associated with any long-term risk in humans.³³ Intravenous tocolytics for uterine relaxation may reduce the need for high concentrations of inhalational agents and hence reduce fetal exposure.³⁴ We used a remifentanil infusion to provide immobilisation of the fetus and analgesia.^{35–37} The relatively high induction dose of fentanyl also contributed to fetal sedation. Total intravenous anaesthesia alone would have required higher cumulative doses of propofol that might induce fetal acidosis.³⁸ Maternal hypothermia has been associated with postoperative fetal bradycardia.³⁹ Maintenance of maternal normothermia via controlled active warming is essential. A prophylactic antibiotic that crosses the placenta was used as sepsis has been recognised as a cause of post-procedure fetal death.^{11,40}

Tocolysis

We achieved adequate and reversible uterine relaxation with sevoflurane 0.5–1.0 MAC alone but also added GTN in case 4.⁴¹ Uterine tone was restored at removal of trocars by terminating these agents at the end of the procedure. Indomethacin, a cyclo-oxygenase-2 inhibitor, was given to reduce the risk of postoperative contractions and preterm labour, although it has recognised fetal side effects such as renal failure, necrotising enterocolitis, intraventricular haemorrhage and closure of the ductus arteriosus^{42,43} and maternal pulmonary oedema.⁴⁴

We also had atosiban and magnesium sulphate available to supplement uterine relaxation. These were required in case 4 to mitigate contractions triggered by an intraperitoneal CO_2 leak. A non-randomised cohort study comparing magnesium sulphate versus atosiban during and after open fetal myelomeningocele repair reported similar short-term uterine outcomes without any serious maternal complications.⁴⁵ Beta-adrenergic agonists and calcium channel blockers are not ideal for this purpose⁴⁶ and new agents are sought.⁴⁷

Fetal management and outcomes

Fetal oxygenation is dependent on maternal blood flow to the uteroplacental circulation, gas exchange across the placenta and fetal umbilical artery flow. Maternal hypotension, increased intra-uterine pressure, fetal bradycardia and hypovolaemia can cause fetal hypoxia.

We maintained maternal blood pressure with a phenylephrine infusion as its effects on placental blood flow are considered beneficial compared with ephedrine.⁴⁸ Compression of the aorta and inferior vena cava by the gravid uterus when the mother lies supine can reduce maternal blood pressure and hence placental flow, especially in the third trimester. We elected not to use a lateral tilt to assist surgical access, and momentary maternal hypotension was only observed during insertion of the trocars; this was assumed to be a result of aortocaval compression at this time.⁴⁹

The fetal circulation is a relatively low-pressure system, with arterial systolic pressure of 45–50 mmHg in preterm neonates at 27 weeks' gestation.⁵⁰ Intrauterine pressure during contractions can reach 60 mmHg but this pressure occurs intermittently, allowing recovery of the circulation between contractions.^{51,52} Continuous inflation of the uterus to a pressure of 15–30 mmHg for surgery compresses the umbilical cord circumferentially and may impede umbilical arterial blood flow.^{53–55} Reduced umbilical vein flow will decrease fetal preload and blood pressure. Furthermore, umbilical artery compression may increase umbilical arterial resistance and create back pressure, promoting flow diversion to the pulmonary circulation through the ductus arteriosus, and increase desaturated blood admixture (Fig. 4).

Fetal intracranial pressure is most likely maintained in equilibrium with intra-uterine pressure via the open fontanelle and soft skull. High uterine inflation pressures, coupled with reduced fetal blood pressure, could also reduce cerebral perfusion. To minimise this effect, uterine inflation pressure was maintained just above 'opening' pressure, as this is reported to be safe.¹¹ Intermittent release of intra-uterine pressure may allow recovery of placental and cerebral blood flow.

Fetal cardiac output is maintained by a high heart rate rather than increased contractility.⁵⁶ Transplacental anaesthetic agents reduce fetal heart rate and myocardial contractility and can contribute to hypoperfusion.⁵⁷ Inhaled sevoflurane at a MAC of 2.4 has been shown to reduce umbilical flow during open fetal surgery⁵⁸ and we maintained a relatively low MAC in our cases. Fetal hypovolaemia can be easily overlooked. The fetal blood volume is approximately 120–160 mL/kg in the second trimester⁵⁹ and the haemoglobin range 115–125 g/L.⁶⁰ A 20 mL blood loss is a major haemorrhage in a fetus weighing 1.0 kg and with a 120 mL circulating blood volume. In addition, there is an increased bleeding tendency due to an immature coagulation system and high evaporative fluid losses.

During EXIT procedures or spina bifida repair with hysterotomy, direct access to the fetus allows monitoring with pulse oximetry, echocardiography, electrocardiography and umbilical blood gas analysis.^{61,62} These monitors cannot be used practically during percutaneous fetoscopy and the ideal monitoring device is yet to be established.

Although cord blood gas analysis provides the best assessment of fetal oxygenation and acid-base status,^{26,63} during fetoscopy this is less reliable because the CO₂ insufflation contaminates the sample. Venepuncture or cordocentesis risk CO₂ embolus into the fetal circulation.²⁵

Umbilical artery flow pulsatility index (PI) and fetal heart rate assessed via umbilical artery doppler in cases 2-5 (Fig. 2) seemed superior to pre- and post-procedural ultrasound and intra-operative visual observation of cord pulsation. The images and dopplers obtained were of good quality but required a dedicated person to monitor PI during the procedure.¹² Monitoring of fetal heart rate and beat-to-beat variability may offer early indications of fetal distress but continuous CTG monitoring is impractical as the gaseous interface prevents beat capture.⁶⁴ Maternal transoesophageal echocardiography has been used to assess umbilical artery blood flow during maternal cardiac surgery and may be useful.⁶⁵ Since prolonged decreases in fetal heart rate or significant changes in umbilical artery flow, especially absent or reversed diastolic flow, are linked with increased perinatal morbidity and mortality,66 immediate measures should be taken.

The aetiology of suspected cerebral periventricular leukomalacia in case 1 was largely unexplained but

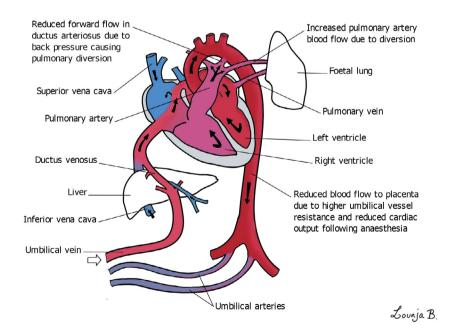

Fig. 4 An illustration outlining plausible effects of intra-uterine pressure and transplacental anaesthesia on fetal circulation during fetoscopic surgery

was in keeping with an undetected insult 2-3 weeks before birth, coinciding with the fetoscopic intervention or thereafter. Reduced cerebral and placental blood flow the leading causes of hypoxic-ischaemic are encephalopathy of the new-born,⁶⁷ hence our measures to increase maternal mean blood pressure from 65 to 70 mmHg in cases 1 and 2 to 80 mmHg in cases 3-5 by means of chronotropes (atropine) and vasopressors (phenylephrine). Neonatal sepsis was possible but the C-reactive protein of <0.2 mg/L at birth did not support this. Acute kidney injury in case 1 neonate was unanticipated. Antenatally, there was no renal dysplasia or bladder outflow tract obstruction. Acute kidney injury can result from indomethacin⁶⁸ or hypoperfusion during fetoscopic intervention (Fig. 4). Beta-lactams such as ceftriaxone have been shown to induce interstitial inflammation in animal fetal kidneys,⁶⁹ therefore we changed the antibiotic prophylaxis to clindamycin for cases 2–5.70

In case 1, the neonatal haemoglobin at birth was 101 g/L which was lower than expected for a premature neonate (mean 165 g/L)⁷¹ and possibly due to blood loss at surgery or sepsis, but this was unlikely to have contributed to the kidney and cerebral injury. Babies born with lower haemoglobin levels following twin-to-twin transfusion syndrome have had preserved renal and cerebral function.⁷²

Postoperative care

Following recovery from general anaesthesia the mothers were monitored in the obstetric high dependency unit for 24–48 h, with vital signs recorded every 4 h and CTG 12 hourly. Pain control was achieved with regular paracetamol and oral morphine as required, in order to minimise fetal and maternal stress-inducing preterm labour.⁷³ A single dose of indomethacin 100 mg was administered PR 6 h following surgery and progesterone 200 mg daily on discharge from hospital to reduce the risk of preterm labour. Indomethacin and atosiban were considered the least likely to be associated with serious adverse drug reactions in the mother.⁷⁴ Obstetric review occurred at one week postoperatively.

Team-working

The challenge of introducing a new procedure should not be underestimated for all staff involved.⁷⁵ We mitigated this by extensive pre-operative multidisciplinary planning.^{76,77} The surgeons visited centres in Brazil and the USA, and the first three operations were attended by experienced fetal obstetric surgeons. There was extensive email correspondence between the UK and Brazilian anaesthetists about anaesthetic techniques. The UK anaesthetic and surgical teams met on several occasions before the procedures to ensure sharing of information and open discussion with the families about surgical and anaesthetic risks to both mother and baby, including image recording before obtaining informed consent.^{78,79} The simulation with the full operating team on the day of surgery familiarised all personnel with the procedure, patient positioning, and laparoscopic and other equipment requirements.

In summary, percutaneous fetoscopic surgery poses many unique anaesthetic issues. These include inducing profound but reversible uterine relaxation, vigilance for maternal or fetal blood loss, transplacental anaesthesia, fetal immobilisation, fetal monitoring, maintenance of maternal mean blood pressure and a pro-active approach to fetal resuscitation. Postoperative measures to reduce the risk of premature delivery are required. The success of intra-uterine myelomeningocele repair relies on a well-coordinated multidisciplinary approach. Maintaining uterine CO_2 inflation pressure close to 'opening pressure' seems prudent.

Acknowledgements

The authors thank Drs O. Long, S. Patel, M. Giombini, and M. Brown also lead nursing officers J. Zhu, F. Saud, Z. Kattah and R. Dasalla for their support. The authors also gratefully acknowledge the honorary medical illustration contributions of L. Bouikhsaine.

Declaration of interests

There are no conflicts of interest.

Funding

None.

References

- Atta CA, Fiest KM, Frolkis AD, et al. Global birth prevalence of spina bifida by folic acid fortification status: a systematic review and meta-analysis. *Am J Public Health* 2016;106:e24–34.
- Yoshizawa J, Sbragia L, Paek BW, et al. Fetal surgery for repair of myelomeningocele allows normal development of the rectum in sheep. *Pediatr Surg Int* 2003;19:162–6.
- Miller JL, Groves ML, Baschat AA. Fetoscopic spina bifida repair. *Minerva Ginecol* 2018;27:27.
- Adzick NS, Thom EA, Spong CY, et al. A randomized trial of prenatal versus postnatal repair of myelomeningocele. N Eng J Med 2011;364:993–1004.
- Danzer E, Adzick NS. Fetal surgery for myelomeningocele: patient selection, perioperative management and outcomes. *Fetal Diagn Ther* 2011;30:163–73.
- 6. Kabagambe SK, Chen YJ, Farmer DL. Fetal surgery for myelomeningocele: current clinical practice and translational research. *Minerva Pediatr* 2017;69:59–65.
- Adzick NS. Fetal surgery for spina bifida: past, present, future. Semin Pediatr Surg 2013;22:10–7.
- Belfort MA, Whitehead WE, Shamshirsaz AA, et al. Fetoscopic open neural tube defect repair: development and refinement of a two-port, carbon dioxide insufflation technique. *Obstet Gynecol* 2017;**129**:734–43.
- Johansen JW. Update on bispectral index monitoring. Best Pract Res Clin Anaesthesiol 2006;20:81–99.

- 10. Kohl T. Percutaneous minimally invasive fetoscopic surgery for spina bifida aperta. Part I: surgical technique and perioperative outcome. *Ultrasound Obstet Gynecol* 2014;**44**:515–24.
- Pedreira DA, Zanon N, Nishikuni K, et al. Endoscopic surgery for the antenatal treatment of myelomeningocele: the CECAM trial. *Am J Obstet Gynecol* 2016;214(111):e111–111.e111.
- Acharya G, Wilsgaard T, Berntsen GK, Maltau JM, Kiserud T. Reference ranges for serial measurements of umbilical artery Doppler indices in the second half of pregnancy. *Am J Obstet Gynecol* 2005;**192**:937–44.
- Ioscovich A, Shen O, Sichel JY, et al. Remifentanil-nitroglycerin combination as an anesthetic support for ex utero intrapartum treatment (EXIT) procedure. J Clin Anesth 2011;23:142–4.
- Woods Jr JR, Plessinger MA, Clark KE. Effect of cocaine on uterine blood flow and fetal oxygenation. JAMA 1987;257:957–61.
- Hering R, Hoeft A, Putensen C, et al. Maternal haemodynamics and lung water content during percutaneous fetoscopic interventions under general anaesthesia. Br J Anaesth 2009;102:523–7.
- Robinson MB, Crombleholme TM, Kurth CD. Maternal pulmonary edema during fetoscopic surgery. *Anesth Analg* 2008;107:1978–80.
- Nivatpumin P, Pangthipampai P, Jirativanont T, Dej-Arkom S, Triyasunant N, Tempeetikul T. Anesthetic techniques and incidence of complications in fetoscopic surgery. J Med Assoc Thai 2016;99:602–10.
- Lamont RF. The pathophysiology of pulmonary oedema with the use of beta-agonists. *BJOG* 2000;107:439–44.
- Sciscione AC, Ivester T, Largoza M, Manley J, Shlossman P, Colmorgen GH. Acute pulmonary edema in pregnancy. *Obstet Gynecol* 2003;101:511–5.
- 20. Seinen LH, Simons SO, van der Drift MA, van Dillen J, Vandenbussche FP, Lotgering FK. Maternal pulmonary oedema due to the use of atosiban in cases of multiple gestation. *Ned Tijdschr Geneeskd* 2013;157:A5316.
- Duron VD, Watson-Smith D, Benzuly SE, et al. Maternal and fetal safety of fluid-restrictive general anesthesia for endoscopic fetal surgery in monochorionic twin gestations. J Clin Anesth 2014;26:184–90.
- 22. Van de Velde M, De Buck F, Van Mieghem T, Gucciardo L, De Koninck P, Deprest J. Fetal Anaesthesia: is this necessary for fetoscopic therapy? *Fetal Mat Med Rev* 2010;21:24–35.
- Luks FI, Deprest J, Marcus M, et al. Carbon dioxide pneumoamnios causes acidosis in fetal lamb. *Fetal Diagn Ther* 1994;9:105–9.
- Hunter JG, Swanstrom L, Thornburg K. Carbon dioxide pneumoperitoneum induces fetal acidosis in a pregnant ewe model. *Surg Endosc* 1995;9:272–7.
- Baschat AA, Ahn ES, Murphy J, Miller JL. Fetal blood-gas values during fetoscopic myelomeningocele repair performed under carbon dioxide insufflation. *Ultrasound Obstet Gynecol* 2018;52:400–2.
- Beard RW, Morris ED. Foetal and maternal acid-base balance during normal labour. J Obstet Gynaecol Br Commonw 1965;72:496–506.
- Van De Velde M, De Buck F. Anesthesia for non-obstetric surgery in the pregnant patient. *Minerva Anestesiol* 2007;73:235–40.
- Arens C, Koch C, Veit M, et al. Anesthetic management for percutaneous minimally invasive fetoscopic surgery of spina bifida aperta: a retrospective, descriptive report of clinical experience. *Anesth Analg* 2017;125:219–22.
- Reitman E, Flood P. Anaesthetic considerations for non-obstetric surgery during pregnancy. *Br J Anaesth* 2011;107(Suppl 1):i72–8.
- **30.** Song R, Ling X, Peng M, Xue Z, Cang J, Fang F. Maternal sevoflurane exposure causes abnormal development of fetal prefrontal cortex and induces cognitive dysfunction in offspring. *Stem Cells Int* 2017;**2017**:6158468.
- Sanders RD, Hassell J, Davidson AJ, Robertson NJ, Ma D. Impact of anaesthetics and surgery on neurodevelopment: an update. *Br J Anaesth* 2013;110(Suppl 1):i53–72.

- **32.** Andropoulos DB. Effect of anesthesia on the developing brain: infant and fetus. *Fetal Diagn Ther* 2018;**43**:1–11.
- 33. Olutoye OA, Baker BW, Belfort MA, Olutoye OO. Food and Drug Administration warning on anesthesia and brain development: implications for obstetric and fetal surgery. *Am J Obstet Gynecol* 2018;218:98–102.
- Davidson AJ, Sun LS. Clinical evidence for any effect of anesthesia on the developing brain. *Anesthesiology* 2018;128:840–53.
- **35.** Van de Velde M, Van Schoubroeck D, Lewi LE, et al. Remifentanil for fetal immobilization and maternal sedation during fetoscopic surgery: a randomized, double-blind comparison with diazepam. *Anesth Analg* 2005;**101**:251–8.
- 36. Smith JA, Donepudi RV, Argoti PS, et al. Exploring the pharmacokinetic profile of remifentanil in mid-trimester gestations undergoing fetal intervention procedures. *Front Pharmacol* 2017;8:11.
- 37. Noskova P, Blaha J, Bakhouche H, et al. Neonatal effect of remifentanil in general anaesthesia for caesarean section: a randomized trial. *BMC Anesthesiol* 2015;15:38.
- Kam PC, Cardone D. Propofol infusion syndrome. *Anaesthesia* 2007;62:690–701.
- **39.** Mann DG, Nassr AA, Whitehead WE, Espinoza J, Belfort MA, Shamshirsaz AA. Fetal bradycardia associated with maternal hypothermia after fetoscopic repair of neural tube defect. *Ultrasound Obstet Gynecol* 2018;**51**:411–2.
- Johnson MP, Sutton LN, Rintoul N, et al. Fetal myelomeningocele repair: short-term clinical outcomes. Am J Obstet Gynecol 2003;189:482–7.
- 41. De Buck F, Deprest J, Van de Velde M. Anesthesia for fetal surgery. *Curr Opin Anaesthesiol* 2008;21:293–7.
- 42. Norton ME, Merrill J, Cooper BA, Kuller JA, Clyman RI. Neonatal complications after the administration of indomethacin for preterm labor. *N Eng J Med* 1993;**329**:1602–7.
- Abou-Ghannam G, Usta IM, Nassar AH. Indomethacin in pregnancy: applications and safety. *Am J Perinatol* 2012;29:175–86.
- Adzick NS. Open fetal surgery for life-threatening fetal anomalies. Semin Fetal Neonat Med 2010;15:1–8.
- **45.** Ochsenbein-Kolble N, Krahenmann F, Husler M, et al. Tocolysis for in utero surgery: atosiban performs distinctly better than magnesium sulfate. *Fetal Diagn Ther* 2018;**44**:59–64.
- 46. Vercauteren M, Palit S, Soetens F, Jacquemyn Y, Alahuhta S. Anaesthesiological considerations on tocolytic and uterotonic therapy in obstetrics. *Acta Anaesthesiol Scand* 2009;53:701–9.
- 47. Chandraharan E, Arulkumaran S. Acute tocolysis. Curr Opin Obstet Gynecol 2005;17:151–6.
- Ngan Kee WD, Khaw KS, Tan PE, Ng FF, Karmakar MK. Placental transfer and fetal metabolic effects of phenylephrine and ephedrine during spinal anesthesia for cesarean delivery. *Anesthe*siology 2009;111:506–12.
- Beard RW, Roberts GM. Supine hypotension syndrome. BMJ 1970;2:297.
- Ibrahim CP. Hypotension in preterm infants. *Indian Pediatr* 2008;45:285–94.
- Devoe LD, Gardner P, Dear C, Searle N. Monitoring intrauterine pressure during active labor. A prospective comparison of two methods. *J Reprod Med* 1989;34:811–4.
- 52. Brar HS, Platt LD, DeVore GR, Horenstein J, Medearis AL. Qualitative assessment of maternal uterine and fetal umbilical artery blood flow and resistance in laboring patients by Doppler velocimetry. *Am J Obstet Gynecol* 1988;**158**:952–6.
- **53.** Adamson SL. Arterial pressure, vascular input impedance, and resistance as determinants of pulsatile blood flow in the umbilical artery. *Eur J Obstet Gynecol Reprod Biol* 1999;**84**:119–25.
- 54. Pfitzner J. Poiseuille and his law. Anaesthesia 1976;31:273-5.
- 55. Trudinger BJ, Giles WB, Cook CM, Bombardieri J, Collins L. Fetal umbilical artery flow velocity waveforms and placental

resistance: clinical significance. Br J Obstet Gynaecol 1985;92:23–30.

- Gilbert RD. Control of fetal cardiac output during changes in blood volume. *Am J Physiol* 1980;238:H80–6.
- Goodman S. Anesthesia for nonobstetric surgery in the pregnant patient. Semin Perinatol 2002;26:136–45.
- Sinskey JL, Rollins MD, Whitlock E, et al. Incidence and management of umbilical artery flow abnormalities during open fetal surgery. *Fetal Diagn Ther* 2018;43:274–83.
- 59. Morris JA, Hustead RF, Robinson RG, Haswell GL. Measurement of fetoplacental blood volume in the human previable fetus. *Am J Obstet Gynecol* 1974;118:927–34.
- 60. Forestier F, Daffos F, Galacteros F, Bardakjian J, Rainaut M, Beuzard Y. Hematological values of 163 normal fetuses between 18 and 30 weeks of gestation. *Pediatr Res* 1986;20:342–6.
- **61.** Mychaliska GB, Bealer JF, Graf JL, Rosen MA, Adzick NS, Harrison MR. Operating on placental support: the ex utero intrapartum treatment procedure. *J Pediatr Surg* 1997;**32**:227–30. discussion 230–1.
- Marwan A, Crombleholme TM. The EXIT procedure: principles, pitfalls, and progress. *Semin Pediatr Surg* 2006;15:107–15.
- 63. Thorp JA, Rushing RS. Umbilical cord blood gas analysis. *Obstet Gynecol Clin North Am* 1999;26:695–709.
- 64. Street P, Dawes GS, Moulden M, Redman CW. Short-term variation in abnormal antenatal fetal heart rate records. *Am J Obstet Gynecol* 1991;165:515–23.
- Wei JF, Wang S, Lu C. Umbilical artery flow monitoring with transesophageal echocardiography during maternal cardiac surgery. *Int J Obstet Anesth* 2019;37:131–5.
- 66. Vasconcelos RP, Brazil Frota Aragao JR, Costa Carvalho FH, Salani Mota RM, de Lucena Feitosa FE, Alencar Junior CA. Differences in neonatal outcome in fetuses with absent versus reverse end-diastolic flow in umbilical artery Doppler. *Fetal Diagn Ther* 2010;28:160–6.
- 67. Douglas-Escobar M, Weiss MD. Hypoxic-ischemic encephalopathy: a review for the clinician. *JAMA Pediatr* 2015;169:397–403.
- Pomeranz A, Korzets Z, Dolfin Z, Eliakim A, Bernheim J, Wolach B. Acute renal failure in the neonate induced by the administration

of indomethacin as a tocolytic agent. *Nephrol Dial Transplant* 1996;**11**:1139–41.

- 69. Nathanson S, Moreau E, Merlet-Benichou C, Gilbert T. In utero and in vitro exposure to beta-lactams impair kidney development in the rat. J Am Soc Nephrol 2000;11:874–84.
- Degenhardt J, Schurg R, Winarno A, et al. Percutaneous minimalaccess fetoscopic surgery for spina bifida aperta. Part II: maternal management and outcome. *Ultrasound Obstet Gynecol* 2014;44:525–31.
- Colombatti R, Sainati L, Trevisanuto D. Anemia and transfusion in the neonate. *Semin Fetal Neonat Med* 2016;21:2–9.
- Lopriore E, Middeldorp JM, Oepkes D, Kanhai HH, Walther FJ, Vandenbussche FP. Twin anemia-polycythemia sequence in two monochorionic twin pairs without oligo-polyhydramnios sequence. *Placenta* 2007;28:47–51.
- Saracoglu A, Saracoglu KT, Alatas I, Kafali H. Secrets of anesthesia in fetoscopic surgery. *Curr Anaesth Crit Care* 2015;5:179–83.
- 74. de Heus R, Mol BW, Erwich JJ, et al. Adverse drug reactions to tocolytic treatment for preterm labour: prospective cohort study. *BMJ* 2009;338:b744.
- Devoto JC, Alcalde JL, Otayza F, Sepulveda W. Anesthesia for myelomeningocele surgery in fetus. *Childs Nerv Syst* 2017;33:1169–75.
- Manser T. Teamwork and patient safety in dynamic domains of healthcare: a review of the literature. *Acta Anaesthesiol Scand* 2009;53:143–51.
- Adzick NS. Fetal surgery for myelomeningocele: trials and tribulations. Isabella Forshall Lecture. J Pediatr Surg 2012;47:273–81.
- 78. Johnson MP, Bennett KA, Rand L, et al. The Management of Myelomeningocele Study: obstetrical outcomes and risk factors for obstetrical complications following prenatal surgery. Am J Obstet Gynecol 2016;215:778.e771–779.
- Gupta N, Farrell JA, Rand L, Cauldwell CB, Farmer D. Open fetal surgery for myelomeningocele. J Neurosurg Pediatr 2012;9:265–73.